Case – Leydig cell hyperplasia

A rare ipsilateral co-occurrence with seminoma highlighting the value of 17-OHP in the evaluation of male infertility

Dhiraj S. Bal[1], Maximilian Fidel[1], Jainik Shah[1], Premal Patel[2]

[1]Max Rady College of Medicine, University of Manitoba, Winnipeg, MB, Canada; [2]Section of Urology, Department of Surgery, University of Manitoba, Winnipeg, MB, Canada

Cite as: Bal DS, Fidel M, Shah J, et al. Case – Leydig cell hyperplasia: A rare ipsilateral co-occurrence with seminoma highlighting the value of 17-OHP in the evaluation of male infertility. *Can Urol Assoc J* 2024;18(5):E175-8. http://dx.doi.org/10.5489/cuaj.8527

Published online January 30, 2024

KEY MESSAGES

- Scrotal ultrasound of this patient revealed ill-defined hypoechoic foci in the right testicle; 17-OHP was detectable, suggesting the presence of LCT-secreting testosterone.
- Azoospermia persisted post-orchiectomy, potentially due to the loss of the functional testicle.
- The case highlights the utility of 17-OHP in evaluating male infertility and the rarity of synchronous occurrence of LCT and seminoma.

INTRODUCTION

Leydig cell tumor (LCT), classified as a sex cord stromal tumor, is an extremely rare but benign condition representing only 1–3% of testicular tumors. Patients may present with testicular swelling and varying levels of androgen/estrogen secretion from the tumor, possibly leading to precocious puberty, gynecomastia, decreased libido, and male factor infertility.[1] Seminoma is a more common pathology, representing 55–60% of testicular malignancies;[2] however, the ipsilateral co-occurrence of the two is extremely rare, with only five reported cases to date.[3-7]

17-hydroxyprogesterone (17-OHP), an intermediate product in the production of testosterone, has traditionally been used to screen and monitor for congenital adrenal hyperplasia.[8] Recently, 17-OHP has gained traction regarding its role in the evaluation of male factor infertility, owing to its ability to be an accurate serum marker of intratesticular testosterone (ITT).[9-11]

Herein, we present the case of a 32-year-old male patient with the co-occurrence of LCT and seminoma who initially presented with secondary male factor infertility that was investigated with 17-OHP.

CASE REPORT

A 32-year-old Caucasian male presented with secondary infertility for two years and was subsequently referred to the Manitoba Men's Health Clinic for further evaluation. The patient had previously fathered three uncomplicated pregnancies with the same partner through natural conception. His partner is a 28-year-old woman who is previously healthy with regular periods. Besides ADHD, for which he takes methylphenidate, the patient is previously healthy and denies any concerns with erections, ejaculation, libido, or energy levels. He is a non-smoker who consumes alcohol socially (~1–2 drinks/week), denies any other substance use, and works as a field manager for a farm.

Hormonal analysis (Table 1) showed his baseline testosterone level was normal, with luteinizing hormone (LH) and follicular-stimulating hormone (FSH) levels suppressed well below reference range. Two consecutive semen analyses revealed normal liquefaction, pH, and volume of semen; however, the patient was found to be azoospermic. With the suppression of pituitary hormones (FSH and LH) and normal testosterone, this suggested the patient may have been using exogenous testosterone, resulting in suppression of the reproductive axis; however, the patient denied supplementing with exogenous testosterone. Furthermore, we measured serum 17-OHP. Based on previous literature, 17-OHP should be undetectable in men taking exogenous testosterone;[9] however, we were able to detect it in this patient with a value of 2.3 nmol/L.

Physical examination showed the patient had normal secondary sexual characteristics and gynecomastia was not present. Genitalia examination revealed a

normal penile shaft and meatus with palpable bilateral vas deference and non-tender testes, with the right testicle being larger and the left being marble-sized and atrophic. This size discrepancy was reported to be stable as long as the patient could remember.

The patient was sent for a scrotal ultrasound (Figure 1) to identify a potential source of high ITT and investigate the size discrepancy. Results revealed two ill-defined hypoechoic foci in the right testicle, with one measuring 1 × 0.5 cm anteriorly in the mid-testicle and the other being a smaller, 3.5 mm lesion seen posteriorly in the upper testicle with increased color flow indicating vascularity. Alpha-fetoprotein (AFP) and lactate dehydrogenase (LDH) were normal at 2 ug/L and 205 U/L, respectively, but beta-human chorionic gonadotropin (hCG) was elevated at 60 IU/L.

Given the findings on ultrasound and an elevated beta-hCG, a right radical inguinal orchiectomy was performed without complications and the specimen was submitted for histopathologic examination. Pathologic examination confirmed the diagnosis of LCT, as well as pure seminoma, graded pT1a (stage 1) and measuring 1.2 cm at maximal dimension (measured as single tumor nodule as both were contiguous [<2 mm apart]), with involvement of the right rete teste and no other high-risk features. Staging computed tomography scan was normal, with no evidence of intra-abdominal or intra-thoracic metastasis, and the patient undertook active surveillance. AFP, beta-hCG, and LDH were all normal postoperatively at 3 ug/L, <1 IU/L, and 196 U/L, respectively. The patient was subsequently monitored with reproductive hormones (Table 2). Unfortunately, semen analyses continue to demonstrate azoospermia.

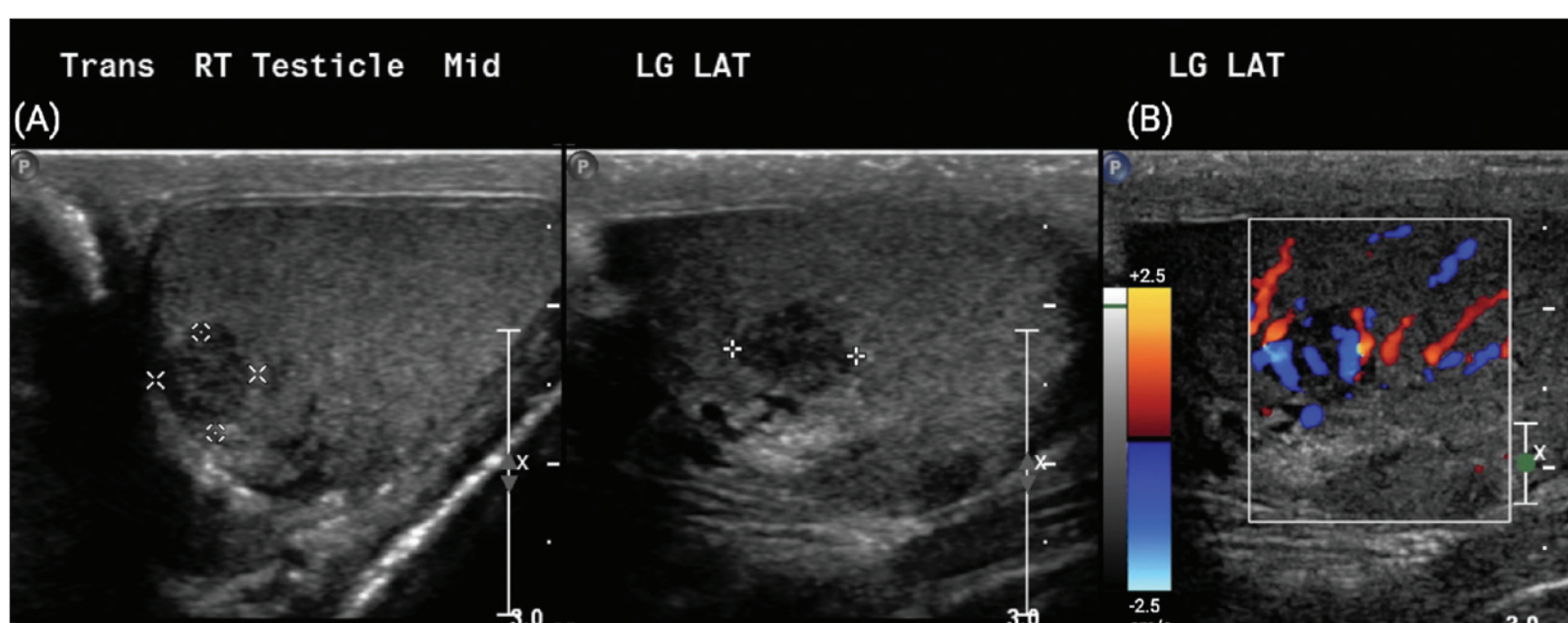

Figure 1. Testicular ultrasound prior to radical inguinal orchiectomy. (A) Ultrasound of scrotum demonstrating hypoechoic foci in the right testicle. (B) Doppler scrotal ultrasound demonstrating vascular flow within the hypoechoic lesion. No varicocele or hydrocele was identified.

Table 1. Hormonal analysis results at time of presentation

Parameter	Case	Normal
Prolactin (ug/L)	12	0–15
TSH (mU/L)	2.1	0.4–4.2
Luteinizing hormone (IU/L)	**<0.1**	2–18
Follicular-stimulating hormone (IU/L)	**0.1**	1.5–15.0
Testosterone (nmol/L)	24.2	9.7–38
Estradiol (pmol/L)	**277**	0–180
17-OHP (nmol/L)	**2.3**	1.5–6.4

Bold indicates values outside of normal reference range. TSH: thyroid-stimulating hormone; 17-OHP: 17-hydroxyprogesterone.

Table 2. Hormonal analysis two months post right inguinal radical orchiectomy

Parameter	Case	Normal
Prolactin (ug/L)	10	0–15
TSH (mU/L)	2.22	0.4–4.2
Luteinizing hormone (IU/L)	**58.8**	2–18
Follicular-stimulating hormone (IU/L)	**126**	1.5–15.0
Testosterone (nmol/L)	**5.9**	9.7–38
Estradiol (pmol/L)	58	0–180

Bold indicates values outside of normal reference range. TSH: thyroid-stimulating hormone; 17-OHP: 17-hydroxyprogesterone.

DISCUSSION

In this case, a patient presented with azoospermia attributable to the excess testosterone secretion by a LCT, leading to suppression of LH and FSH through negative feedback. This case highlights the utility of serum 17-OHP in the evaluation of male infertility, a relatively newer tool that has not been widely adopted. 17-OHP was detectable in this patient, confirming the production of ITT, whereas exogenous testosterone use, which was initially considered as a potential etiology, would result in an undetectable serum 17-OHP.[9]

Upon pathologic analysis, it was found the patient additionally had pure seminoma, a rare synchronous occurrence, with only six total cases now being reported in the literature. Table 3 summarizes clinical information on all current reported cases of LCT

Table 3. Summary of reported cases of synchronous Leydig cell tumor and seminoma in an ipsilateral testicle

Case	Year reported	Age	Chief complaint	Associated clinical symptoms	Hormonal abnormalities detected	Laterality	Mass size: seminoma/LCT	Associated GCT	Benign or malignant LCT	Treatment
1[4]	1968	34	NA	None	NA	NA	3.2cm/1.5 cm	Seminoma	Benign	Orchiectomy, radiotherapy
2[7]	1979	39	Reduced libido	Cryptorchidism	NA	NA	Total size: 1 cm	Seminoma	Benign	Orchiectomy
3[6]	1984	34	NA	None	NA	NA	3.2 cm/1.2 cm	Seminoma	Benign	Orchiectomy, radiotherapy
4[3]	1998	24	NA	None	NA	R	3.5 cm/1 cm	Seminoma, embryonic carcinoma, choriocarcinoma	Benign	Orchiectomy
5[5]	2018	38	Testicular swelling	None	NA	L	6 cm/1 cm	Seminoma	Benign	Orchiectomy
6	2023	32	Secondary Infertility	Larger R testicle size	Suppressed pituitary hormones, high estradiol	R	Total size: 1.2 cm	Seminoma	Benign	Orchiectomy

GCT: germ cell tumor; L: left; LCT: Leydig cell tumor; R: right; NA: not available.

co-occurring with seminoma, with the mean age of these patients being 33.5±5.4 years. One patient presented with reduced libido and cryptorchidism due to elevated estrogen levels, one patient presented with unilateral testicular swelling, and our patient presented with secondary infertility and unilateral testicular size discrepancy.

Post-orchiectomy, our patient unfortunately had a marked reduction in testosterone. This is most likely due to the left testicle being atrophic at baseline and with the functional right testicle being removed, testosterone production fell, along with a large, appropriate rise in LH and FSH. This is similar to a case of LCT presenting with infertility reported by Hibi et al, where a patient also had a left atrophic testicle and upon removal of the right testicle with LCT; the patient had low testosterone with persistent azoospermia, potentially due to the inability of the atrophic testicle to compensate.[1]

While LCT is typically benign (>90%), a radical inguinal orchiectomy is used as the treatment of choice.[1,5] In all five previous cases of reported seminoma and LCT, this was also used as the treatment of choice, with two cases using adjuvant radiotherapy. As for recurrence, some cases of LCT with low malignant potential can recur with metastasis and distinguishing this from seminoma is crucial, as they do not typically respond to chemotherapy or radiotherapy.[5] For this reason, Obiorah et al discussed the utility of immunohistochemistry to confirm histologic diagnosis in the case of challenging testicular tumors.[5]

CONCLUSIONS

We report the rare co-occurrence of seminoma and LCT, with this being the sixth case in the literature. This was associated with secondary infertility in our patient, and we highlight the utility of 17-OHP in assessing ITT levels, aiding in the diagnosis and management of male factor infertility.

COMPETING INTERESTS: The authors do not report any competing personal or financial interests related to this work.

This paper has been peer-reviewed.

REFERENCES

1. Hibi H, Yamashita K, Sumitomo M, et al. Leydig cell tumor of the testis, presenting with azoospermia. *Reprod Med Biol* 2017;16:392-5. https://doi.org/10.1002/rmb2.12046
2. Giona, S. The epidemiology of testicular cancer. *Exon Publications* 2022:107-16. https://doi.org/10.36255/exon-publications-urologic-cancers-epidemiology-testicular-cancer
3. Mikata N, Imao S, Nakamura K, et al. The Leydig cell tumor and combined germ cell tumor in the unilateral testis. A case report. *Jap J Urol* 1998;89:507-10. https://doi.org/10.5980/jpnjurol1989.89.507
4. Mitchinson MJ, Salaman JR, Arno J. Seminoma and interstitial-cell tumour of the testis. *Br J Surg* 1968;55:32-3. https://doi.org/10.1002/bjs.1800550109
5. Obiorah IE, Kyrillos A, Ozdemirli M. Synchronous Leydig cell tumor and seminoma in the ipsilateral testis. *Case Rep Urol* 2018;2018:1-4. https://doi.org/10.1155/2018/8747131
6. Johnson DW, Smedley H, Sikora K. Interstitial (Leydig) cell tumour and seminoma of the same testis. *Br J Radiol* 1984;57:103-4. https://doi.org/10.1259/0007-1285-57-673-103

7. Borrelli D, Giusti G, Forti G, et al. Rare association of testicular pathology: Interstitial cell tumor and seminoma. *Policlinico Sez Chir* 1979;86:563-7.
8. White PC. Neonatal screening for congenital adrenal hyperplasia. *Nat Rev Endocrinol* 2009;5:490-8. https://doi.org/10.1038/nrendo.2009.148
9. Lima TFN, Patel P, Blachman-Braun R, et al. Serum 17-hydroxyprogesterone is a potential biomarker for evaluating intratesticular testosterone. *J Urol* 2020;204:551-6. https://doi.org/10.1097/JU.0000000000001016
10. Lima TFN, Rakitina E, Blachman-Braun R, et al. Evaluation of a serum 17-hydroxyprogesterone as a predictor of semen parameter improvement in men undergoing medical treatment for infertility. *Can Urol Assoc J* 2021;15:E340-5. https://doi.org/10.5489/cuaj.6846
11. Amory JK, Coviello AD, Page ST, et al. Serum 17-hydroxyprogesterone strongly correlates with intratesticular testosterone in gonadotropin-suppressed normal men receiving various dosages of human chorionic gonadotropin. *Fertil Steril* 2008;89:380-6. https://doi.org/10.1016/j.fertnstert.2007.02.059

CORRESPONDENCE: Dr. Dhiraj S. Bal, Max Rady College of Medicine, University of Manitoba, Winnipeg, MB, Canada; bald@myumanitoba.ca