

Prostate cancer detection with magnetic resonance imaging (MRI)/cognitive fusion biopsy: Comparing standard and targeted prostate biopsy with final prostatectomy histology

James Ryan¹; Mark P. Broe²; Diarmaid Moran²; David Mulvin²; Eric Heffernan³; Niall Swan⁴; Deirdre E. Moran³

¹Beaumont Hospital, Dublin, Ireland; ²Urology, St. Vincent's University Hospital, Dublin, Ireland; ³Radiology, Vincent's University Hospital, Dublin, Ireland; ⁴Pathology, Vincent's University Hospital, Dublin, Ireland

Cite as: Ryan J, Broe MP, Moran D, et al. Prostate cancer detection with magnetic resonance imaging (MRI)/cognitive fusion biopsy: Comparing standard and targeted prostate biopsy with final prostatectomy histology. *Can Urol Assoc J* 2021 February 12; Epub ahead of print. <http://dx.doi.org/10.5489/cuaj.6951>

Published online February 12, 2021

Abstract

Introduction: The use of multiparametric magnetic resonance imaging (MRI) with targeted biopsies of the prostate improves the diagnosis of clinically significant prostate cancer. Recent studies have shown that targeted prostate biopsies also more accurately predict final histopathology after radical prostatectomy (RP). There are three broad techniques for performing MRI-targeted prostate biopsy: cognitive MRI/ultrasound (US) fusion, software MRI/US fusion, and in-bore MRI-guided. Current practices recommend that a standard systematic 12-core prostate biopsy be performed, as well as targeted biopsies in patients with positive MRI findings. This study aimed to evaluate the accuracy of histological grading of cognitive MRI/US fusion prostate biopsy by comparing the histology from the targeted biopsy specimens (TB), standard systematic specimens (SB), and the combination of both (CB) specimens with the final histological grade from subsequent prostatectomy.

Methods: A retrospective, single-center review of 115 patients who underwent standard systematic and cognitive MRI/US-targeted biopsy of the prostate before undergoing a RP between 2016 and 2019 was performed. MRI findings, biopsy, final histology International Society of Urological Pathology (ISUP) grades, and patient demographics were collected. Cochran's Q test and McNemar test were used to compare the differences in upgrading, downgrading, and concordance between each biopsy group.

Results: The concordance between SB, TB, and CB biopsy were 28.7%, 49.6%, and 50.4%, respectively. There was no significant difference in concordance between TB and CB. Patients were more likely to be downgraded on the final histology when comparing CB with TB alone (26.1% vs. 16.5%, $p < 0.05$). In cases where an ISUP grade 1 cancer was diagnosed on TB ($n = 24$), there was a 62.5% chance that the final histology would be upgraded. In the

same sample, when combined with a SB, the risk of upgrading on final histology reduced to 37.5%.

Conclusions: Although grading concordance between TB and CB were similar, the concomitant use of a SB significantly reduced the rate of upgrading in the final RP histopathology. CB may result in better decision-making regarding treatment options and also have implications for intraoperative planning.

Introduction

Prostate cancer is the most common malignancy diagnosed in men (1). It is estimated that one in seven men will be diagnosed with the disease during their lifetime (2). Men with a clinical suspicion of prostate cancer based on a high prostate-specific antigen (PSA) or abnormal digital rectal examination (DRE) would traditionally be offered a standard transrectal ultrasound-guided biopsy of the prostate. This approach has led to the under-detection of clinically significant prostate cancer and the overdiagnosis of clinically insignificant cancer, resulting in either over-treatment or repeated investigations under active surveillance (3). Studies have shown that multiparametric magnetic resonance imaging (mpMRI) combined with MRI-targeted biopsy improves the detection of clinically significant prostate cancer and reduces the likelihood of detecting a clinically insignificant cancer (4,5). There are three broad techniques for performing MRI-targeted prostate biopsy: ‘cognitive’ MRI/US fusion, software MRI/US fusion and in-bore MRI-guided. The cognitive fusion approach requires the physician to review the MRI and cognitively register the location of the suspected lesion on US and guide the biopsy gun towards the target. The software MRI/US fusion technology fuses the MRI picture with the images in real time on the US probe. The in bore MRI guided technique uses MRI compatible biopsy tools however this is limited by availability and cost. All of these techniques seem to yield similar results in the detection of clinically significant cancer (6–8).

Concomitant standard biopsies are still recommended to reduce the risk of missing targeted areas of interest and the significant risk of false negatives on mpMRI (9). There is strong evidence to suggest the improvement in the detection of clinically significant prostate cancer when combining standard and MRI-targeted biopsy (10–13).

Gleason score (GS) remains one of the most valuable prognostic factors and a vital part in determining the best choice of treatment. If the patient chooses to proceed with surgery, GS also plays an important role in determining the need for a lymph node dissection and also suitability for a nerve-sparing procedure, which is a key factor in maintaining potency postoperatively (14). Therefore, improving the concordance of prostate biopsies with final radical prostatectomy specimens will likely improve the functional and oncological outcomes for patients. A Large meta-analysis highlighted the limited concordance between standard prostate biopsies and final histological grade, approximately 60%, with histology upgraded in 30% of cases and downgraded in 10% of cases (15). The concordance of MRI-targeted biopsies and final histology has been shown to be anywhere from 60% to 90% (10,16–18),.

no study to date has evaluated the correlation of ‘cognitive’ MRI/US fusion targeted biopsy and standard biopsy with the final radical prostatectomy specimen.

Therefore, the aim of this study was to evaluate the accuracy of histological grading of ‘cognitive’ MRI/US fusion targeted biopsy and standard biopsy with the final histological grade obtained from subsequent radical prostatectomy.

Methods

A retrospective single-centre study was carried out. A review of 362 patients who underwent a ‘cognitive’ MRI/US fusion targeted prostate biopsy between 2016 and 2019 was performed. Patients who subsequently proceeded to radical prostatectomy (115 of the 362) were included in the study. Patient demographics, radiological and histological data were collected on all patients.

Patients were referred to the rapid access prostate cancer clinic as per the National Cancer Control Programme guideline (19). After consultation with a consultant urologist, patients were either referred directly for a standard prostate biopsy, mpMRI or close PSA surveillance. All patients who underwent pre-biopsy mpMRI were performed on a 1.5T MRI scanner (Siemens Magnetom Avanto). During this study period there was also a large scale international change in approach to prostate cancer diagnostics. Previously mpMRI was only performed in the setting of a negative prostate biopsy or prior to commencing active surveillance. However, since 2018 all men with a clinical suspicion of localised prostate cancer underwent pre-biopsy mpMRI in keeping with the latest guidelines (9,20). The mpMRI protocol followed PI-RADS guidelines with T2-weighted, diffusion-weighted and dynamic contrast-enhanced sequences. The mpMRI images were reported by senior radiologists with subspecialist experience in prostate MRI and assigned a PI-RADS score (21). Patients with a PI-RADS score of 3 or greater subsequently proceeded to TRUS-guided prostate biopsy, with a combination of standard systematic 12-core biopsy and cognitive MRI/US fusion targeted biopsy being performed in all patients. The biopsies were performed exclusively by four radiologists who reviewed the MRI prior to performing the biopsies. A minimum of 2 cores were taken for each targeted lesion followed by a standard 12 core biopsy.

The indication for radical prostatectomy was taken in line with European Association of Urology (EAU) guidelines. All radical prostatectomies (RP) were performed either with an open approach or robotic-assisted laparoscopic approach by experienced urologists. Biopsy and RP specimens were assessed by two highly experienced uro-pathologists and all specimens were discussed at a multi-disciplinary team meeting. Where there was discrepancy the specimen was reviewed at a pathologists departmental meeting. For the TB, SB and CB specimens, the overall grade was based on the highest GS achieved in each biopsy. The results of these biopsies were compared to the GS of the radical prostatectomy specimen. Gleason scores were reported in concordance with the International Society of Urological Pathology (ISUP) guidelines (22). Gleason scores were reported as groups 1 to 5 and significant prostate cancer was defined by an ISUP grade equal or greater than 2.

Data was exported to Minitab for analysis and statistical significance was considered at $p < 0.05$. Cochran's Q Test was used to test for the difference in concordance, upgrading and downgrading with final histology between SB, TB and CB. McNemar test was used to compare difference in concordance between each biopsy group head to head. Qualitative data was tested with the Fischer exact test and continuous data was tested with the Student t-test.

Results

Patient demographics, radiological findings and number of biopsies performed are shown in Table 1. The mean prostate volume was 39.4cc. mpMRI identified a single index lesion with a PI-RADS score of 3 in 13.9% (n=16) of cases, 4 in 52.1% (n=60) of cases and 5 in 23.5% (n=27) of cases. Of note, a PI-RADS score was not assigned for 12 patients (10.5%) – these MRIs were performed prior to PI-RADS becoming a standard reporting requirement.

The overall ISUP grade for standard, targeted and combined prostate biopsy as well as the ISUP grade of the final RP specimen is shown in Table 2. This table highlights the significant number of ISUP grade 1 cancers diagnosed in the SB group compared to the TB or CB group (41.7% (n=48) vs 20.8%, (n=24) vs 14.8% (n=17), $p < 0.05$). The final pathological stage from the radical prostatectomy specimen is shown in Figure 1.

Figures 2 and 3 show the grading concordance rates between targeted, standard and combined biopsy and RP grades in all specimens and in specimens with ISUP > 1 on final RP histology respectively. The concordance rate was significantly lower with SB (26%), compared to the TB (46.1%) and CB (48.1%). Cochran's Q test was used to test the difference between the three groups. This test highlighted a statistically significant difference in all categories whether it was for concordance ($p < 0.001$), upgrading ($p < 0.001$) or downgrading ($p < 0.001$). McNemar test was performed to compare each group head to head. Again the difference was statistically significant between all groups in terms of upgrading and downgrading with final histology specimen. The TB and CB groups were concordant ($p = 0.32$), due to the fact that the TB grade is often the highest grade lesion and therefore will determine CB grade. The upgrading rate in RP specimens decreased by 9.6% when SB was combined with TB. In the CB group, 33.1% of cases were downgraded on final RP specimens.

PI-RADS 4 and 5 lesions had a similar level of concordance between target biopsy and final RP histology compared to PI-RADS 3 lesions (53.3% v 55.6% v 37.5%, $p < 0.05$). There were similar levels of upgrading and downgrading of targeted biopsies with final RP specimen histology in PI-RADS 4 and 5 lesions respectively, 28.3% versus 26% and 18.3% versus 18.5%.

A sub-group analysis of TB specimens including only ISUP grade 1 (n=24) showed that there was a significant increase in upgrading on final RP histology in this group (62.5%, n=15). However, the addition of standard systematic 12-core biopsy resulted in a significant decrease in the rate of upgrading in the final RP specimen in this group (37.5%, n=9 v 62.5%, n=15). If all ISUP grade 1 specimens are excluded from the targeted biopsy cohort,

concordance remained similar (52.7%, n=48) while there was a significant decrease in the rate of upgrading in final RP histology (13.6%, n=15).

Discussion

The literature has demonstrated the benefit of MRI to detect clinically significant prostate cancer compared to traditional TRUS-guided standard 12-core prostate biopsy. The PRECISION trial showed that pre-biopsy MRI with or without target biopsy led to fewer men undergoing biopsy, more clinically significant cancers being diagnosed and less over-detection of clinically insignificant cancers (5). Many studies have shown that MRI-targeted biopsy has an improved detection rate for clinically significant prostate cancer and better concordance with prostatectomy compared to standard TRUS biopsy (17,18,23). Current European Association of Urology (EAU) guidelines recommend mpMRI prior to biopsy in men with a clinical suspicion of prostate cancer either based off an elevated PSA or abnormal DRE (24). The findings in this study further support the benefit of pre-biopsy MRI in the diagnostic pathway of men with a clinical suspicion of prostate cancer.

In our study, TB identified clinically significant cancer in 77.4% (n=89) of cases. SB diagnosed ISUP grade 1 cancers far more frequently compared to TB. In this sample, we found a significant difference in concordance with the final histology at prostatectomy between TB and SB. This finding is in contrast to a study by Diamand et al. that suggested that concordance between standard and target biopsy with final RP histology was similar (49.4% v 51.2%) (16). Diamand et al. performed a large retrospective study reviewing 443 patients who had positive MRI findings who underwent MRI/fusion target biopsy and radical prostatectomy to compare SB, TB and CB with final RP histology. Concordance in ISUP grade between SB, TB and CB was 49.4%, 51.2% and 63.2% respectively. This paper also found that the addition of SB combined with TB significantly increased concordance with final RP histology (16). Our results further confirm that the MRI-guided pathway with targeted biopsy outperforms standard biopsy alone in the investigation of men with a clinical suspicion of prostate cancer.

The level of concordance with cognitive-fusion targeted biopsy in this study is similar to other studies examining MRI/US fusion technology or in bore MRI-targeted biopsy techniques (10,16). Puech et al. compared cognitive fusion versus MRI/US fusion targeted biopsy and found no difference in cancer detection rate (25). Wysock et al. also demonstrated that overall cancer detection rate was similar between the above biopsy techniques (26). However both studies were limited as they did not include radical prostatectomy specimens as a standard. This suggests that the cognitive-fusion technique used in TB is comparable to other techniques in predicting grade group concordance with final RP histology. TB also resulted in fewer ISUP grade 1 cancers being diagnosed compared to standard biopsy. There are also questions regarding the benefit of concomitant SB given that TB should accurately biopsy the index lesion leading to a prediction of the final RP histology. The use of SB may result in the diagnosis of clinically insignificant prostate cancer leading to overtreatment or costly/invasive active surveillance programmes. Recent large multi-centre studies have examined the benefit of concomitant standard biopsy in patients with positive

MRI findings to predict final RP histology and found there was a significant improvement in grading concordance by adding SB (10,11,16). Ploussard et al. compared grade group concordance of software MRI/US fusion target biopsy, systematic 10-core biopsy and RP histology in 478 consecutive patients who had positive MRI imaging. Concordance between TB and CB histology and final RP histology was 45.2% and 51.7% respectively. They found that grade group concordance between biopsy and final RP histology improved with the addition of a systematic biopsy. SB also reclassified a small number of cases towards a higher-risk category and, therefore, concluded that systematic biopsy could alter treatment decision making (10). In our study, in ISUP grade one cancers (n=24) that were diagnosed on targeted biopsy, the concomitant use of a SB upgraded the histology in 29.1 % (n=7) of cases. In this sub-group, 62.5% (n=15) of TB were upgraded on final RP histology, compared to 37.5% (n=9) when combined with a SB.

In our study we found a similar level of concordance between TB and CB biopsy with final RP histology). However, with the concomitant use of a standard biopsy, the level of upgrading in final RP specimen histology reduced significantly compared to TB alone (. These findings suggest that TB and CB concordance with final RP histology are very similar, however there is a higher chance that final RP histology will be upgraded when compared with TB alone versus CB. Ploussard et al. revealed similar results with upgrading on final histo-pathology decreasing by 22% when combining both target and standard biopsy histology (10).

To our knowledge, this is the largest study comparing ‘cognitive’ MRI/US fusion targeted biopsy and final RP specimen histology. However, several limitations should be highlighted. This was a single-centre retrospective review that only included patients with abnormal MRI findings who went on to have a RP. Patients who went on to an active surveillance regimen or radiotherapy were not included in the study. There was also some heterogeneity in the MRI data, especially in cases where the MRI was performed in an outside centre. . Finally, some of the MRIs (n=12) performed earlier in the study cohort did not have an assigned PI-RADS score as these were performed prior to PI-RADS scoring becoming standard practice.

Conclusions

In conclusion, this study further supports the image-guided pathway with MRI +/- targeted biopsy in men with a clinical suspicion of prostate cancer. Although grading concordance between TB and CB were similar, the concomitant use of a SB significantly reduced the rate of upgrading in final RP histopathology. CB may result in better decision-making regarding treatment options and also have implications for intra-operative planning. Prospective multicentre trials will need to explore this topic further before SB is excluded in patients with positive MRI findings.

References

1. Litwin MS, Tan H-J. The Diagnosis and Treatment of Prostate Cancer: A Review. *JAMA*. 2017 Jun;317(24):2532–42.
2. Rawla P. Epidemiology of Prostate Cancer. *World J Oncol* [Internet]. 2019/04/20. 2019 Apr;10(2):63–89. Available from: <https://pubmed.ncbi.nlm.nih.gov/31068988>
3. Ahmed HU, El-Shater Bosaily A, Brown LC, Gabe R, Kaplan R, Parmar MK, et al. Diagnostic accuracy of multi-parametric MRI and TRUS biopsy in prostate cancer (PROMIS): a paired validating confirmatory study. *Lancet (London, England)*. 2017 Feb;389(10071):815–22.
4. Schoots IG, Roobol MJ, Nieboer D, Bangma CH, Steyerberg EW, Hunink MGM. Magnetic resonance imaging-targeted biopsy may enhance the diagnostic accuracy of significant prostate cancer detection compared to standard transrectal ultrasound-guided biopsy: a systematic review and meta-analysis. *Eur Urol*. 2015 Sep;68(3):438–50.
5. Kasivisvanathan V, Rannikko AS, Borghi M, Panebianco V, Mynderse LA, Vaarala MH, et al. MRI-Targeted or Standard Biopsy for Prostate-Cancer Diagnosis. *N Engl J Med*. 2018 May;378(19):1767–77.
6. Moore CM, Robertson NL, Arsanious N, Middleton T, Villers A, Klotz L, et al. Image-guided prostate biopsy using magnetic resonance imaging-derived targets: a systematic review. *Eur Urol*. 2013 Jan;63(1):125–40.
7. Cerantola Y, Haberer E, Torres J, Alameldin M, Aronson S, Levental M, et al. Accuracy of cognitive MRI-targeted biopsy in hitting prostate cancer-positive regions of interest. *World J Urol*. 2016 Jan;34(1):75–82.
8. Cornud F, Roumiguié M, Barry de Longchamps N, Ploussard G, Bruguière E, Portalez D, et al. Precision Matters in MR Imaging-targeted Prostate Biopsies: Evidence from a Prospective Study of Cognitive and Elastic Fusion Registration Transrectal Biopsies. *Radiology*. 2018 May;287(2):534–42.
9. Barentsz JO, Richenberg J, Clements R, Choyke P, Verma S, Villeirs GM, et al. EAU-ESTRO-SIOG Guidelines on Prostate Cancer. Part 1: Screening, Diagnosis, and Local Treatment with Curative Intent. *Cochrane database Syst Rev*. 2019 Apr;22(4):746–57.
10. Ploussard G, Beauval J-B, Lesourd M, Almeras C, Assoun J, Aziza R, et al. Added Value of Concomitant Systematic and Fusion Targeted Biopsies for Grade Group Prediction Based on Radical Prostatectomy Final Pathology on Positive Magnetic Resonance Imaging. *J Urol*. 2019 Dec;202(6):1182–7.
11. Ploussard G, Borgmann H, Briganti A, de Visschere P, Fütterer JJ, Gandaglia G, et al. Positive pre-biopsy MRI: are systematic biopsies still useful in addition to targeted biopsies? *World J Urol*. 2019 Feb;37(2):243–51.
12. Marliere F, Puech P, Benkirane A, Villers A, Lemaitre L, Leroy X, et al. The role of MRI-targeted and confirmatory biopsies for cancer upstaging at selection in patients considered for active surveillance for clinically low-risk prostate cancer. *World J Urol*. 2014 Aug;32(4):951–8.
13. Rouviere O, Puech P, Renard-Penna R, Claudon M, Roy C, Mege-Lechevallier F, et al. Use of prostate systematic and targeted biopsy on the basis of multiparametric MRI in biopsy-naive patients (MRI-FIRST): a prospective, multicentre, paired diagnostic study. *Lancet Oncol*. 2019 Jan;20(1):100–9.
14. Ficarra V, Novara G, Ahlering TE, Costello A, Eastham JA, Graefen M, et al.

- Systematic review and meta-analysis of studies reporting potency rates after robot-assisted radical prostatectomy. *Eur Urol.* 2012 Sep;62(3):418–30.
15. Cohen MS, Hanley RS, Kurteva T, Ruthazer R, Silverman ML, Sorcini A, et al. Comparing the Gleason prostate biopsy and Gleason prostatectomy grading system: the Lahey Clinic Medical Center experience and an international meta-analysis. *Eur Urol.* 2008 Aug;54(2):371–81.
 16. Diamand R, Oderda M, Al Hajj Obeid W, Albisinni S, Van Velthoven R, Fasolis G, et al. A multicentric study on accurate grading of prostate cancer with systematic and MRI/US fusion targeted biopsies: comparison with final histopathology after radical prostatectomy. *World J Urol.* 2019 Oct;37(10):2109–17.
 17. Porpiglia F, DE Luca S, Passera R, Manfredi M, Mele F, Bollito E, et al. Multiparametric-Magnetic Resonance/Ultrasound Fusion Targeted Prostate Biopsy Improves Agreement Between Biopsy and Radical Prostatectomy Gleason Score. *Anticancer Res.* 2016 Sep;36(9):4833–9.
 18. Lanz C, Cornud F, Beuvon F, Lefevre A, Legmann P, Zerbib M, et al. Gleason Score Determination with Transrectal Ultrasound-Magnetic Resonance Imaging Fusion Guided Prostate Biopsies--Are We Gaining in Accuracy? *J Urol.* 2016 Jan;195(1):88–93.
 19. National Prostate Cancer GP Referral Guideline [Internet]. Dublin: National Cancer Control Programme; 2018. Available from: <https://www.hse.ie/eng/services/list/5/cancer/profinfo/resources/gpreferrals/nccp-prostate-cancer-gp-referral-guideline.pdf>
 20. NICE Guidance - Prostate cancer: diagnosis and management: © NICE (2019) Prostate cancer: diagnosis and management. *BJU Int.* 2019 Jul;124(1):9–26.
 21. Turkbey B, Rosenkrantz AB, Haider MA, Padhani AR, Villeirs G, Macura KJ, et al. Prostate Imaging Reporting and Data System Version 2.1: 2019 Update of Prostate Imaging Reporting and Data System Version 2. *Eur Urol.* 2019 Sep;76(3):340–51.
 22. Epstein JI, Egevad L, Amin MB, Delahunt B, Srigley JR, Humphrey PA. The 2014 International Society of Urological Pathology (ISUP) Consensus Conference on Gleason Grading of Prostatic Carcinoma: Definition of Grading Patterns and Proposal for a New Grading System. *Am J Surg Pathol.* 2016 Feb;40(2):244–52.
 23. Borkowetz A, Platzek I, Toma M, Renner T, Herout R, Baunacke M, et al. Direct comparison of multiparametric magnetic resonance imaging (MRI) results with final histopathology in patients with proven prostate cancer in MRI/ultrasonography-fusion biopsy. *BJU Int.* 2016 Aug;118(2):213–20.
 24. Mottet N, Bellmunt J, Bolla M, Briers E, Cumberbatch MG, De Santis M, et al. EAU-ESTRO-SIOG Guidelines on Prostate Cancer. Part 1: Screening, Diagnosis, and Local Treatment with Curative Intent. *Eur Urol.* 2017 Apr;71(4):618–29.
 25. Puech P, Rouvière O, Renard-Penna R, Villers A, Devos P, Colombel M, et al. Prostate cancer diagnosis: multiparametric MR-targeted biopsy with cognitive and transrectal US-MR fusion guidance versus systematic biopsy--prospective multicenter study. *Radiology.* 2013 Aug;268(2):461–9.
 26. Wysock JS, Rosenkrantz AB, Huang WC, Stifelman MD, Lepor H, Deng F-M, et al. A prospective, blinded comparison of magnetic resonance (MR) imaging-ultrasound fusion and visual estimation in the performance of MR-targeted prostate biopsy: the PROFUS trial. *Eur Urol.* 2014 Aug;66(2):343–51.

Figures and Tables

Fig. 1. Final pathological stage in the radical prostatectomy specimen.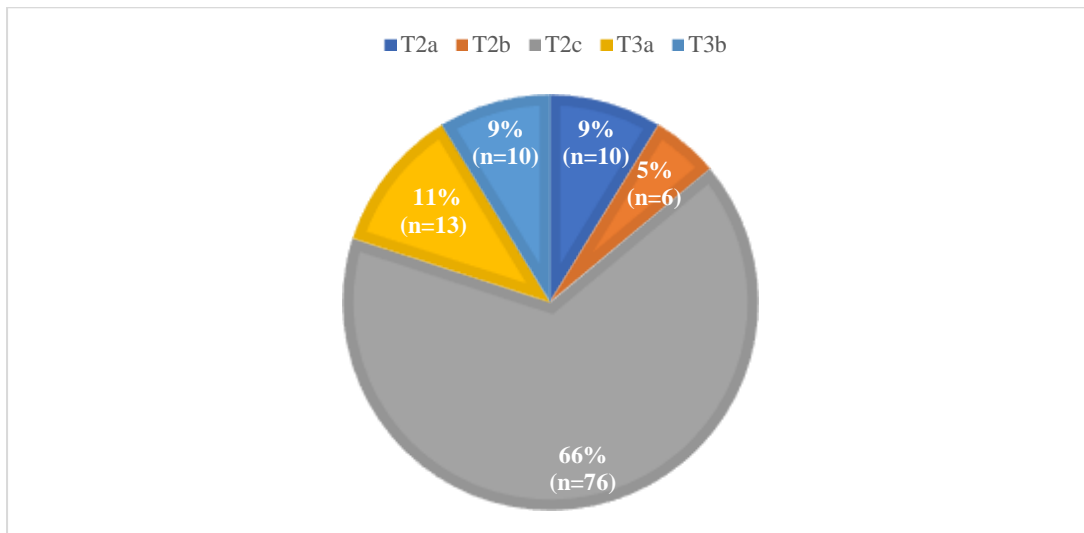 **Fig. 2.** Rates of concordance, upgrading and downgrading with final radical prostatectomy specimen by standard systematic specimens (SB), targeted biopsy specimens (TB), and combined biopsy specimens (CB).

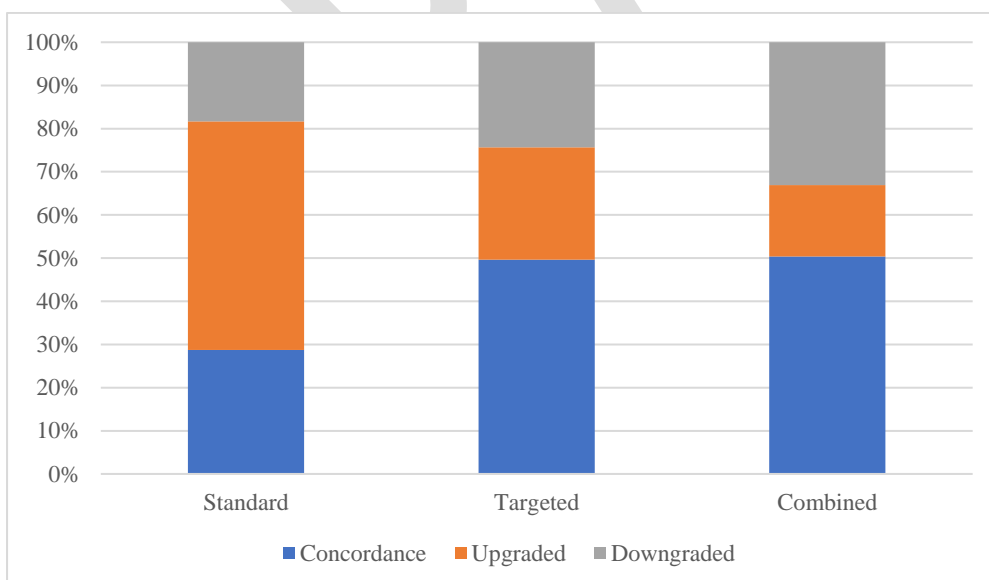

Fig. 3. Rates of concordance, upgrading, and downgrading with final radical prostatectomy (RP) specimen by standard systematic specimens (SB), targeted biopsy specimens (TB), and combined biopsy specimens (CB) in patients with final RP histology International Society of Urological Pathology (ISUP) grade >1 (n=104).



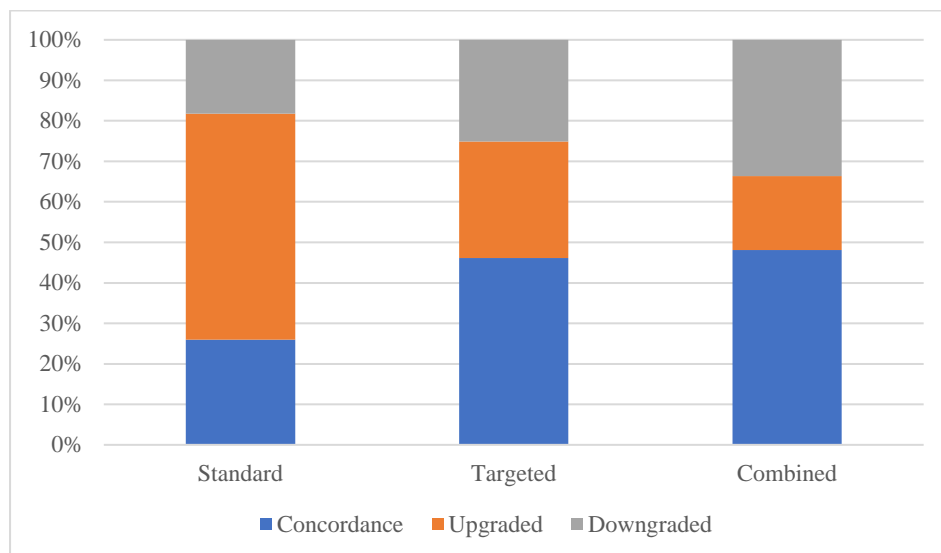

Age, mean, years	62.7 (51–74)
PSA, mean, ng/ml	7.43 (1.5–19.7)
Prostate volume, mean, cc	39.4 (14–147)
Number of target lesions	
1	91 (79.1%)
2	17 (14.8%)
3	4 (3.5%)
4	1 (0.8%)
PI-RADS score	
3	16 (13.9%)
4	60 (52.2%)
5	27 (23.5%)
Unknown	12 (10.4%)
Mean target lesion size, mm	12.13 (5–30)
Mean number of target cores	4.6 (2–7)
Mean number of standard cores	12 (12)

PI-RADS: Prostate Imaging Reporting & Data System; PSA: prostate-specific antigen.

Table 2. ISUP grades of SB, TB, SB + TB biopsies and final RP specimen

ISUP grade	Standard	Target	Combined	RP specimen
Negative	5 (4.3%)	2 (1.7%)	–	–
1	48 (41.7%)	24 (20.9%)	18 (15.6%)	11 (9.6%)
2	20 (17.4%)	37 (32.2%)	35 (30.4%)	55 (47.8%)
3	17 (14.8%)	29 (25.2%)	29 (25.2%)	36 (31.3%)
4	19 (16.6%)	18 (15.6%)	22 (19.2%)	6 (5.2%)
5	6 (5.2%)	5 (4.4%)	11 (9.6%)	7 (6.1%)

ISUP: International Society of Urological Pathology; RP: radical prostatectomy; SB: standard systematic specimens; TB: targeted biopsy specimens.