Case — Mixed epithelial and stromal tumours: A rare pediatric renal tumour

Elena G. Gibson¹; Neha Batra¹; Jennifer B. Gordetsky, MD¹; David Kelly, MD²; Pankaj P. Dangle, MD²

1 University of Alabama at Birmingham School of Medicine, Birmingham, AL, United States; 2 Children's Hospital of Alabama, University of Alabama at Birmingham, Birmingham, AL, United States

Cite as: Can Urol Assoc J 2019;13(1):E22-4. http://dx.doi.org/10.5489/cuaj.5425

Published online July 24, 2018

Introduction

Mixed epithelial and stromal tumour (MEST) is a renal neoplasm with a mixture of solid and cystic components and microscopic findings of epithelial and stromal cells within the tumour.¹ MESTs are most often seen in adult females, commonly during perimenopausal ages (40–50 years).¹

Some believe MEST and cystic nephroma (CN) represent a spectrum of the same tumour process, and the term "renal and epithelial stromal tumour" was first proposed by Turbiner et al in 2007 to better encapsulate both MEST and CN.^{1,2} More recently, the 2016 World Health Organization classification of tumours combined adult CN and MEST under the term "mixed epithelial and stromal tumour family."³ Although CN/MEST is recognized as one diagnosis in adults, recent studies describe pathologial and genetic differences between adult CN/MEST and pediatric CN.^{3,4} Since similar relationships between pediatric MEST and CN have not been defined, it is important to recognize MEST as a distinct potential diagnosis in a pediatric patient with a renal neoplasm.

Case report

A previously healthy 14-year-old male presented to the emergency department with blunt trauma to his right flank resulting from a football injury. With signs of gross hematuria present, a computerized tomography (CT) scan was performed. The CT scan revealed a cystic, heterogeneous (Bosniak IIF/III) mass in the anteromedial aspect of the right kidney, measuring about 6 x 8 cm in size, with evidence of hemorrhage and enhancement (Figs. 1A–D). The mass was well-circumscribed, and there was no evidence of metastases, other masses, perinephric hematoma, or regional adenopathy. A urinalysis was consistent with hematuria.

Options to perform a robotic, laparoscopic, or open nephrectomy were discussed with the family, and the decision was made to proceed with a robotic procedure. Due to concerns regarding malignancy, a right robotic radical nephrectomy and regional lymphadenectomy were performed. Although a partial nephrectomy would be ideal in a patient this age, the case was discussed with multiple adult and pediatric urologists, and a complete nephrectomy was recommended due to the centralized location of the tumour and suspicions for malignancy. Histopathological evaluation of the renal tumour revealed a well-circumscribed lesion with mixed stromal and cystic elements. The epithelium consisted of tubules with microcystic and macrocystic dilatation, and epithelial cells ranged from low cuboidal to columnar. The cyst septa contained excess smooth muscle and a small number of mononuclear inflammatory cells, but no sheets of embryonal blastemal cells. The absence of blastemal cells ruled out cystic nephroblastoma and cystic partially differentiated nephroblastoma, and the excess smooth muscle in the septa was suggestive of MEST rather than cystic nephroma, in which cystic components with thin fibrous septa would be expected.^{3,5,6} Special positive immunoperoxidase stains in the septal stromal cells for estrogen and progesterone receptors confirmed the presence of MEST and ruled out pediatric cystic nephroma (Figs. 2A-D). Evaluation of the right hilar lymph nodes revealed mild sinus histiocytosis and mild patchy hemorrhage, with no evidence of metastasis.

The patient recovered well from the surgery and a decision to follow up with abdominal ultrasound and chest radiograph every six months for two years was made. At his 18-month followup visit, the patient was symptom-free and imaging showed a normal left kidney and no evidence of recurrence or metastasis. The patient and his family decided against genetic testing for DICER1 mutations.

Discussion

To the best of our knowledge, only five cases of MEST in a pediatric patient have been reported in the current literature, and only two occurred in young males.^{2,7-9} Similar to our patient, most reports of pediatric MEST occurred during

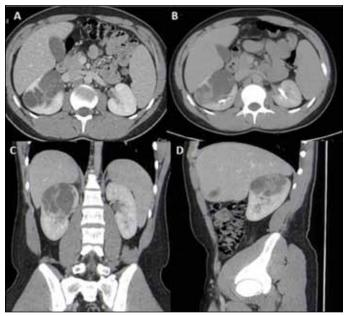

Fig. 1. Computed tomography (CT) images of abdomen showing renal mass.

adolescence.^{2,7-9} Details of MEST cases in pediatric males are outlined in Table 1. The two previously reported cases in adolescent males were diagnosed during evaluations of hematuria (microscopic and gross), and both patients underwent a partial nephrectomy.^{2,7} Similar microscopic findings of epithelial and stromal components diagnosed the tumours as MEST in all three cases. On immunohistochemical evaluation, stains revealed estrogen receptor and desmin or actin expression within the stromal cells of all three tumours, and progesterone receptor expression was reported in two of the cases, including ours.^{2,7,8}

In addition to MEST, the differential diagnosis for this type of renal lesion in an adolescent includes a cystic, partially differentiated nephroblastoma, a cystic nephroblastoma, and a cystic nephroma. ^{5,6,10} All of these may present with or without a palpable mass and symptoms such as flank pain, hematuria, and abdominal pain. ⁶ However, partially differentiated nephroblastomas (peak before two years old), cystic nephroblastomas (peak 3–4 years old), and cystic nephromas (peak before two years old) typically occur at younger ages compared to pediatric cases of MEST (12–14 years old). ⁵

Radiological features among pediatric cystic renal lesions can be similar; therefore, histological evaluation is

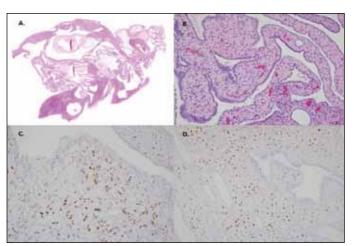

Fig. 2. (A) Low magnification of cystic renal tumour. (B) Thin sepate with cuboidal epithelial lining. The cells lack cytologic atypia or mitoses, but stroma contains spindled cells and some simple tubules. (C) Estrogen receptor positivity in spindled stromal cells. (D) Progesterone receptor positivity in spindled stromal cells.

necessary to establish a final diagnosis.⁶ In our case, the absence of blastic components, atypical cells, and mitoses helped us rule out cystic nephroblastoma and congenital mesoblastic nephroma.^{5,6} Differentiating a MEST from a CN is often more difficult because of shared clinical and morphological characteristics.^{2,3,7}

Although CN/MEST is recognized as one diagnosis in adults, pediatric CN remains distinct from both adult CN/ MEST and pediatric MEST. Adult CNs often demonstrate a wavy, ropy collagen with a cellular stroma uncommon in pediatric CNs.³ While both adult and pediatric CNs exhibit estrogen receptor activity, pediatric CNs more often express DICER1 mutations and lack inhibin reactivity.^{3,11} In addition to differences from adult CN, typical histological characteristics of pediatric CN^{3,5} differ from findings in pediatric MEST.^{2,7,8} In children, CNs are primarily cystic structures with fibrous septa, but reports of MEST in children describe tumours with solid and stromal components, as well as spindle cells on pathological examination.^{2,3,7,8} The presence of DICER1 mutations in pediatric CN, but not adult CN/MEST, may warrant future evaluations of DICER1 mutations in pediatric MESTs.³ In addition to pediatric CN, DICER1 mutations are associated with other neoplasms, including familial pleuropulmonary blastomas, ovarian sex cord-stromal tumours, and embryonal rhabdomyosarcomas. 11 Determining the sta-

| Case | Age | Presentation | Size (cm) | Location | Surgery | Pathology | No recurrence |
|-------------------------|-----|---------------------------|-----------------|-------------------|-----------------------------|--|---------------|
| Choy et al ² | 14 | Microscopic hematuria | 2.0 x 1.5 x 0.8 | R lower pole | Robotic partial nephrectomy | Epithelial & stromal Stromal ER +, PR +, actin + | 9 months |
| Teklali et al 7 | 12 | Gross hematuria | 5.0 | L upper pole | Partial nephrectomy | Epithelial & stromal Stromal ER +, actin +, desmin +, PR: NA | 48 months |
| Present | 14 | Blunt trauma hematuria | 7.0 x 4.0 x 3.0 | R anteromedial | Robotic radical nephrectomy | Epithelial and stromal elements Stromal cells ER+, PR+, desmin+ | 18 months |

ER: estrogen receptor; L: left; NA: not available; PR: progesterone receptor; R: right

tus of DICER1 mutations in pediatric MEST patients could not only help describe the relationship between pediatric CN and MEST, but findings could influence patient care and future surveillance activity.

MESTs are typically benign lesions, although a few cases of malignant transformation have been reported in adult patients; thus, surveillance for recurrence or metastasis is required.¹² In all reported cases of pediatric MEST, surgical treatment was successful, and there were no signs of recurrence or metastases on followup.^{2,7-9}

Conclusion

Similarities in presentation and differences in management exist among pediatric patients presenting with cystic renal tumours. ^{5,6} Increasing the awareness and understanding of pediatric MEST could help provide the most appropriate and effective care for these patients.

Competing interests: The authors report no competing personal or financial interest related to this work.

Funding: At the time of authorship, Ms. Gibson was supported by the National Center for Advancing Translational Sciences of the National Institutes of Health under award number TL1TR001418.

This paper has been peer-reviewed.

References

- Turbiner J, Amin MB, Humphrey PA, et al. Cystic nephroma and mixed epithelial and stromal tumour of kidney: A detailed clinicopathologic analysis of 34 cases and proposal for renal epithelial and stromal tumour (REST) as a unifying term. Am J Surg Pathol 2007;31:489-500. https://doi.org/10.1097/ PAS.0b013e31802bdd56
- Choy B, Gordetsky J, Varghese M, et al. Mixed epithelial and stromal tumour of the kidney in a 14-year-old boy. Ural Int 2012;88:247-8. https://doi.org/10.1159/000334335
- Li Y, Pawel BR, Hill DA, et al. Pediatric cystic nephroma is morphologically, immunohistochemically, and genetically distinct from adult cystic nephroma. Am J Surg Pathol 2017;41:472-81. https://doi.org/10.1097/PAS.000000000000816
- Cajaiba MM, Khanna G, Smith EA, et al. Pediatric cystic nephromas: Distinctive features and frequent DICER1 mutations. *Hum Pathol* 2016;48:81-7. https://doi.org/10.1016/j.humpath.2015.08.022
- Van den Hoek J, de Krijger R, van de Ven K, et al. Cystic nephroma, cystic partially differentiated nephroblastoma, and cystic Wilms' tumour in children: A spectrum with therapeutic dilemmas. *Urol Int* 2009;82:65-70. https://doi.org/10.1159/000176028
- Greco F, Faiella E, Santucci D, et al. Ultrasound imaging of cystic nephroma. J Kidney Cancer VHL 2017;4:1-9. https://doi.org/10.15586/jkcvhl.2017.79
- Teklali Y, Piolat C, Durand C, et al. Mixed epithelial and stromal renal tumour in a 12-year-old boy. J Ped Urol 2010;6:320-3. https://doi.org/10.1016/j.jpurol.2009.10.010
- Hara N, Kawaguchi M, Murayama S, et al. Mixed epithelial and stromal tumour of the kidney in a 12-year-old girl. Pathol Int 2005;55:670-6. https://doi.org/10.1111/j.1440-1827.2005.01888.x
- Vergine G, Drudi F, Spreafico F, et al. Mixed epithelial and stromal tumour of kidney: An exceptional renal neoplasm in an 8-year-old prepubertal girl with isolated clitoral hypertrophy. *Pediatr Hematol Oncol* 2012;29:89-91. https://doi.org/10.3109/08880018.2011.637285
- Boybeyi O, Karnak I, Orhan D, et al. Cystic nephroma and localized renal cystic disease in children: Diagnostic clues and management. J Pediatr Surg 2008;43:1985-9. https://doi.org/10.1016/j. jpedsurg.2008.04.006
- Faure A, Atkinson J, Bouty A, et al. DICER1 pleuropulmonary blastoma familial tumour predisposition syndrome: What the paediatric urologist needs to know. J Ped Urol 2016;12:5-10. https://doi.org/10.1016/j.jpurol.2015.08.012
- Arriola AGP, Taylor BL, Ma S, et al. Malignant mixed epithelial and stromal tumour of the kidney with 2 simultaneous renal carcinomas in a male patient: Case report and review of the literature. Int J Surg Pathol 2018;26:56-63. https://doi.org/10.1177/1066896917720032

Correspondence: Dr. Pankaj P. Dangle, Children's Hospital of Alabama, University of Alabama at Birmingham, Birmingham, AL, United States; Pankaj.dangle@childrensal.org